

Use of Second Harmonic Generation (SHG) and 2-Photon Emission (2PE) Imaging to Quantify and Describe the Structure of Tissue Fibrosis in the Rat TNBS Intestinal Fibrosis Model

Johnson, Laura¹; Chen, Li³; Rodansky, Eva S.¹; Moons, David S.²; Petitjean, Mathieu³; Higgins, Peter D. R.¹; Stidham, Ryan W.¹ ¹Internal Medicine, University of Michigan, Ann Arbor, MI, United States. ²Genesis Imaging Services, Pharmanest, Princeton, NJ, United States. ³Pathology, University of Michigan, Ann Arbor, MI, United States.

BACKGROUND

- Intestinal fibrosis is the dominant cause of complication and surgery in Crohn's disease. • Strictures have increased collagen content, but collagen structure and networks in fibrotic intestine are poorly understood.
- Architectural changes in the collagen matrix induce and propagate fibrosis.
- However, with current methods, it is difficult to quantify collagen organization in tissue. • Trichrome staining is the histological standard to identify collagen. However, it is not
- amenable to quantification (or automation)
- Second Harmonic Generation (SHG) imaging and two-photon excitation fluorescence (2PE) imaging enables:
 - Stain-free and label-free imaging
 - Preserves tissue microarchitecture
 - Can analyze standard histological sections (i.e. FFPE)
 - Extremely sensitive (0.39 μ M resolution at 20x)
 - Quantification of tissue collagen content
 - Quantification of collagen fiber organization

AIMS

- 1) To determine whether SHG, 2PE can detect changes in tissue collagen associated with the progression of intestinal fibrosis
- 2) To determine if collagen fiber organization correlates with biochemical and histological fibrosis
- 4) To determine whether SHG and 2PE can differentiate between normal, inflammed, and fibrotic intestine

METHODS

Rat TNBS colitis and fibrosis model

- Female Lewis rats
- Intrarectal TNBS (2,4,6-Trinitrobenzenesulfonic acid) • acute (d2, d4, d7) single, 15 mg dose
- chronic (d14, d28) weekly, escalating doses (15 mg to 60 mg)
- Fibrotic gene expression (col1A1, col III, IGF-1, TGF β) • Outcomes: Inflammatory gene expression (IL-1 β , TNF α)
 - α SMA protein expression

Histology (Trichrome staining for collagen)

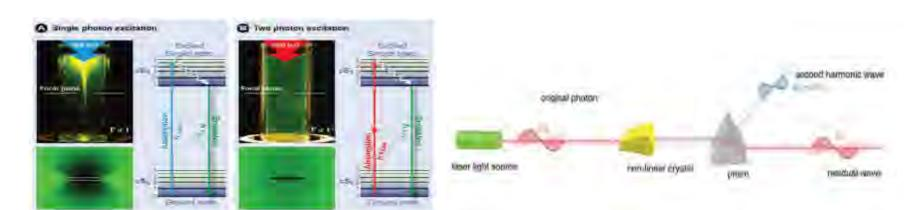

SHG and 2PE Imaging

- Unstained, deparaffinized FFPE slides
- GENESIS^R 200 imaging system (HistoIndex), high (0.39 μM) resolution
- Two optical methods • SHG Second Harmonic Generation method (transmission), 390 nM (collagen I, III)
- Two photon fluorescence (2PE), 550 nM (NADPH, NADH) • Tissue ROIs delineating the epithelium, submucosa (lamina propria) and muscularis
- ROI selections were reviewed by a pathologist
- (D.M., blinded to the experimental groups)
- Image Analysis (proprietary algorithms/software) of collagen
- Collagen content
- 2. Reticulation Index (%) = # of branching points/total length of the skeleton. Tortuosity = walking (geodesic) length/distance between the fiber end points.

<u>Outcomes</u>

- SHG collagen objects, tortuosity, and reticulation • Histological comparison of SHG to Trichrome staining
- Gene expression
 - Inflammatory genes: IL-1 β , TNF α Fibrotic genes: col1A1, col III, TGFβ, IGF-1
- α SMA Protein expression

<u>Analysis</u>

- Analyzed full thickness, submucosa, muscularis and epithelial ROIs • Rationale for tissue sub-analysis
 - Epithelial loss due to ulceration (acute phase) or scarring (fibrotic phase)
 - Fibrosis initially develops from activated lamina propria myofibroblasts
- Muscularis hypertrophy and architectural distortion via collagen infiltration
- R package (Pearson correlation) cor.test

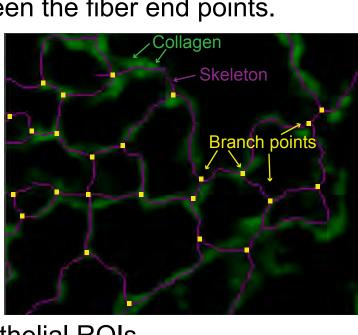

TNBS cvcles

4

NBS d14

TNBS d28

flammatory

fibrotic

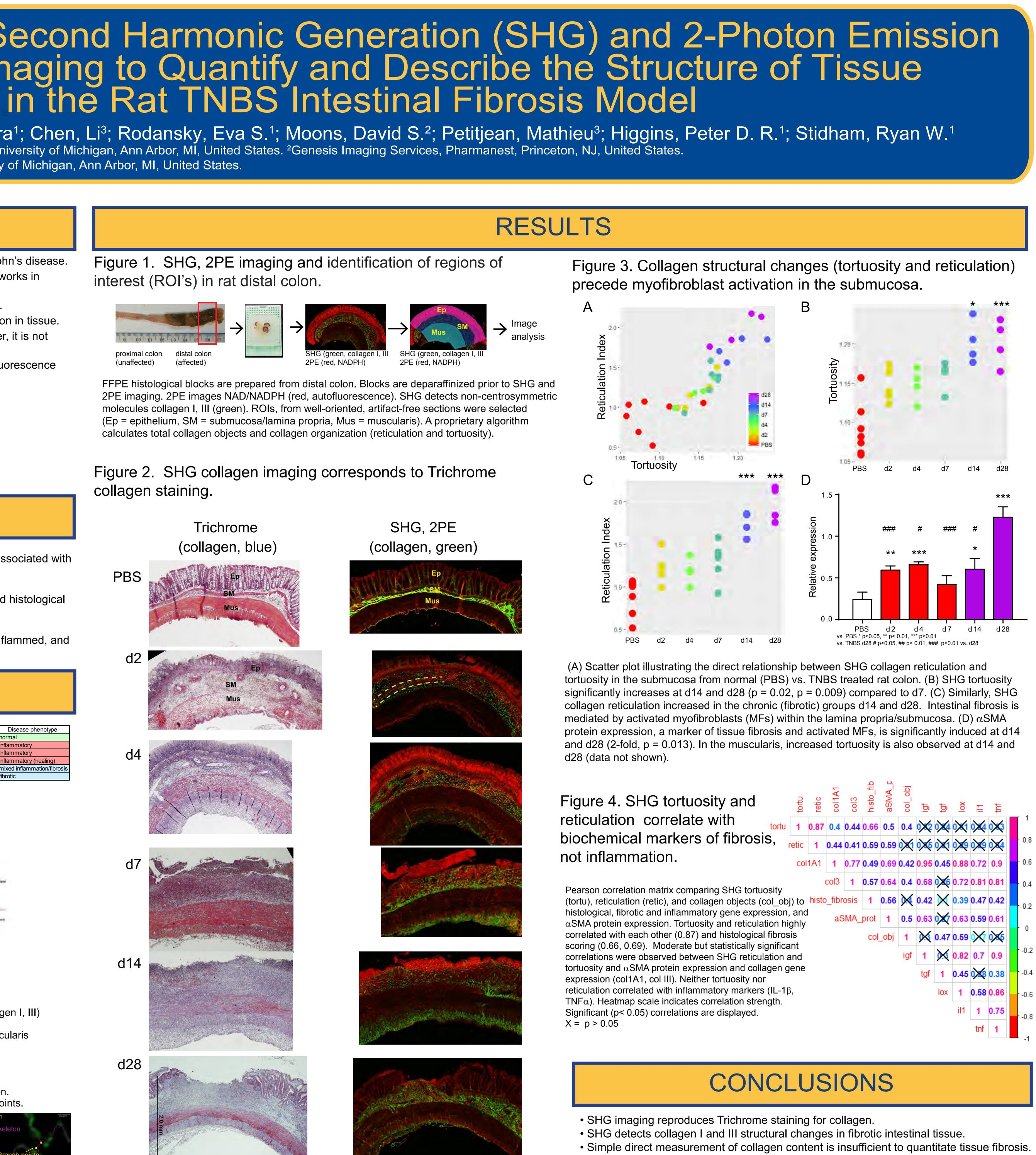

Histological sections comparing Trichrome and SHG collagen staining in normal colon (PBS) vs. colon from acute (d2, d4, d7) and chronic TNBS (d14, d21) rats. Trichrome staining (blue). SHG signal (green). In the normal colon, collagen is tightly organized within the submucosa/lamina propria (SM). In the acute colitis phase (d2, d4, d7), the SM collagen is dispersed by tissue edema. However, the collagen architecture is maintained as evidenced by concentric rings of collagen (yellow dashed line in d2). In the chronic (fibrotic) disease (d14, d28), disorganized collagen deposition distorts the entire architecture of the SM, and extends into the muscularis layer. An increased NAD/NADPH autofluorescence (red) in areas was observed in a majority of acute sections and a subset of the d14 sections. However, no increased signal was observed in the most fibrotic group (d28). High NADPH staining co-localized with neutrophils and with extra tissue neutrophil exudate, suggesting this may reflect increased oxidative stress.

tortu	retic	col1A1	col3	histo_fib	aSMA_p	col_obj	igf	tgf	No	<u>.</u>
1	0.87	0.4	0.44	0.66	0.5	0.4	∞⁄2	•≫4	0×1	<u>)</u> >
etic	1	0.44	0.41	0.59	0.59	0×1	0005	X 1	※	<u>)</u>
col	1A1	1	0.77	0.49	0.69	0.42	0.95	0.45	0.88	0.7
		col3	1	0.57	0.64	0.4	0.68	0×6	0.72	0.8
) to	histo	_fibr	osis	1	0.56	⋈	0.42	×	0.39	0.4
and ghly		aS	MA_	prot	1	0.5	0.63	※	0.63	0.5
S				col	_obj	1	⋈	0.47	0.59	ò
nt nd						igf	1	⋈	0.82	0.
ene							tgf	1	0.45	<u>)</u> >
,								lox	1	0.5
									il1	1
										tn

- However, measurement of collagen morphometrics correlates with biochemical metrics of tissue fibrosis, including col1A1, col III gene expression, α SMA protein expression and histological scoring.
- SHG tortuosity and reticulation are independent of inflammatory gene expression. • Collagen structural changes (as evidenced by increased tortuosity and reticulation) precede induction of α SMA protein and MF activation.
- Future work will evaluate these image analysis tools for assessment of strictures in human Crohn's disease.

